e-ISSN 2248 - 9142 print-ISSN 2248 - 9134



International Journal of

Current Pharmaceutical & Clinical Research



www.ijcpcr.com

BASED ON FLEISCHNER SOCIETY 2017; DIAGNOSIS OF ATTENDANT PULMONARY NODULES NOTICED ON CT SCAN IMAGES

¹Gopalakrishnan, ²Divya Naidu, ³Abubacker Sulaiman.

¹Assistant Professor of Radiodiagnosis, ²Assistant Professor of Radiodiagnosis, ³Professor of Radiodiagnosis, Bhaarath Medical college and Hospital, Affiliated to Bharath Institute of Higher Education & Research, Chennai, India.

ABSTRACT

Lung cancer is connected with high mortality. It can identify more pulmonary nodules on computed tomography (CT) chest scans. High adherence to appropriate follow-up of positive results, including imaging or interventional approaches. Which is an important aspect of pulmonary nodule diagnosis. In present study is diagnosis of attendant pulmonary nodules noticed on CT scan images. This is a retrospective analysis at Bhaarath Medical college and Hospital, Chennai. We first identified CT chest scans between January 1 to Feb 28, 2022, that demonstrated one or more pulmonary nodules equal to or greater than 6mmin diameter. We observed that surgical resection or biopsy, or bronchoscopy for trans bronchial biopsy and cytology and radiological follow-up of the pulmonary nodule. The size of the pulmonary nodules was significantly larger 17.82mm vs. 11.94 mm, P 0.01 in the follow-up group. We were analyzed, and 126 (8.6%) met inclusion criteria. Out of the 82 patients who received follow-up, 43.9% (N 36) were referred for interventional biopsy including surgical and trans bronchial biopsies. In addition, 7.3% (N =6) and 43.9% (N=36) were referred for surgical resection and repeat CT chest scan, respectively (Figure 1). In our study, 34.9% (N =44) of the patients with pulmonary nodules were non adherent to any form of follow-up. Our study demonstrated a high adherence rate to follow up imaging investigation for pulmonary nodules greater than 6mm identified on CT chest scans at our healthcare facility. These findings reflect the current reality of present pulmonary nodule diagnosis and also strongly. There is needs for enhancements in the current perform of pulmonary nodule diagnosis at healthcare center.

Key words Pulmonary Nodules, Benign, Extra Pulmonary Nodules, Malignant, Ct Scan Factors.

INTRODUCTION

Pulmonary nodules are heterogeneous and it is nonspecific, representing a spectrum of benign and malignant etiologies. It is presently based totally on Fleischner Society 2017 recommendations of radiology in hazard stratification of detected nodules and the notion of appropriate imaging surveillance interval. Risk stratification is primarily based on positive radiological features which include nodule length, marginal spiculation, nodule place, growth charge, and presence of concurrent emphysema and pulmonary fibrosis. And also consist of affected person threat elements which include age, own family records, smoking history, and publicity to asbestos, uranium, and radon.1-2

These nodules are small, focal, rounded radiographic opacities that may be solitary/ more than one. A solitary pulmonary nodule is an unmarried, well-circumscribed, radiographic opacity that measures up to three cm in diameter and is surrounded completely by means of an aerated lung. 3 there may be no associated atelectasis, hilar enlargement, and pleural effusion. Which are normally asymptomatic nodules. Focal pulmonary lesions which are 3 cm in diameter are known as lung masses and are reputed to represent bronchogenic carcinoma until proven otherwise. The supervision of folks who present with lung hundreds and symptomatic nodules.4

Corresponding Author: - Dr. Gopalakrishnan Email: gpl.krishnan02@gmail.com

Pulmonary nodules are regularly detected on chest computed tomography (CT) scans. An included fitness gadget file found that the incidence of pulmonary nodules increased periodically from 2012 to 2019, with high-quality findings on approximately 25%–30% of all chest CT scans suggesting that nodules had been recognized an awful lot greater often than formerly stated.⁵

Many studies have verified the frequency of lung nodules to be between 25% and fifty one% in healthy person volunteers and lung most cancers screening populations with almost one-fourth of these people having 1–6 nodules on a low–dose chest CT. Increased use of chest CT scans and extra consciousness among popular radiologists have brought about this upward push in nodule identity. Many of these nodules are of benign etiology, whilst others grow to be number one lung cancer or metastases from an extrapulmonary primary neoplasm. The incidence of pulmonary metastasis in people with extrapulmonary malignancies is ready 54%.6

The management of lung nodules detected by the manner has been sincerely described within the literature. The guidelines for the control of strong nodules by way of the Fleischner Society have been published in 2013, and separate pointers were issued for sub-solid nodules. The British Thoracic Society tips posted in August 2015 for the control of pulmonary nodules seen on a CT test emphasize size evaluation primarily based on the quantity of the nodule rather than its diameter and supersede the Fleischner Society hints in the UK.

All CT scans of the thorax have to be reconstructed and archived with contiguous skinny sections ≤1.5 mm, commonly 1.0 mm to permit the radiologist to exactly signify and degree small pulmonary nodules. Nodules less than 1 cm in diameter is taken into consideration small⁸ and the morphology of such nodules is tough to characterize. Our look aimed to diagnose attendant pulmonary nodules noticed on CT scan snapshots based totally on Fleischner society 2022

MATERIAL AND METHODS

This study is a retrospective analysis of CT chest scans completed at Bhaarath Medical College and Hospital, Chennai. between January 1 and Feb 28, 2022. Institutional ethics committee approval was obtained. A waiver of the requirement to obtain informed consent was obtained from the ethics committee. Given the retrospective nature of the study, it was not registered in a publicly accessible clinical trials registry. No funding was utilized for the study.

The CT chest images were available in the Intele Viewer PACS system, using the search filter criteria "chest" and specified "CT" imaging modality. *is search yielded various CT chest imaging protocols, including high resolution CT, pulmonary embolism, lung nodule, and thoracic aorta scans with and without the use of

intravenous contrast. All CT chest studies were obtained with helical technique by using GE Discovery HD 750, GE Lightspeed VCTXT, and GE Revolution (GE Healthcare, Milwaukee, WI, USA) CT scanner. CT images were obtained with the following parameters: tube voltage, 100 kVp (for BMI < 30) and 120 kVp (for BMI > 30); tube rotation, 0.5–1.0 sec; tube current, 20 mA; reconstruction thickness, 1.25–2.5 mm.

Our inclusion criterion was one or more nodules within the lung parenchyma or pleura with the largest dimension equal to or greater than 6mm in a CT chest study without previous radiological evidence of pulmonary nodules, lung cancer, or metastasis. If there were multiple nodules identified, then the largest dimension taken from the largest nodule was recorded. *e size threshold of 6mm was chosen to reflect the Fleischner Society 2017 guidelines which recommended imaging follow-up in all solid and ground-glass pulmonary nodules without benign features above this size limit. We included nodules of all shape (round or nonround), location (subpleural, perifissural, and parenchymal), margin (smooth, lobulated, and spiculated), and density except benign calcification (solid, part solid, or ground-glass opacity). Patients over the age of 18 were included.

After identifying patients with one or more pulmonary nodules that meet our study criteria, we searched for evidence of follow-up at a later time which is defined as repeat CT chest imaging indicated for pulmonary nodule follow-up, surgical resection or biopsy of the lung nodule or suspected lung metastatic disease, or bronchoscopy for cytology or transbronchial tissue biopsy. The search for follow-up was completed using the Care-Connect the Health Viewer system which is a provincial patient database for imaging, laboratory, or pathology results in British Columbia, Canada.

We searched for CT chest imaging, pathology, or cytology reports that were completed after the initial positive finding. The date on which the pathology or cytology sample was collected was recorded as the date of interventional follow-up. The occurrence of surgical resection such as lobectomy was noted from the pathology records. The outcomes of the study were the rate of pulmonary nodule follow-up and the time to completion of radiological or interventional follow-up.

The chi-squared test was used to analyse the difference in patient age and sex. Fisher's exact test was used to examine the differences in the city of residence and primary language between the two groups. A P value < 0.05 was considered to indicate statistical significance. Data were analyzed using SAS Software.

RESULTS

Baseline patient characteristics are described in Table 1.there was no significant difference in mean age or distribution in sex between the patients adherent vs. non adherent to follow-up. The majority of the patient

population from both groups resided in the city of Chennai. Most of the patients in our study population communicated in Tamil as their primary language.

The size of the pulmonary nodules was significantly larger (17.82mm vs. 11.94 mm, P 0.01) in the follow-up group. A total of 500 CT chest reports completed between January 1 to feb 28, 2022, were analyzed, and 126 (8.6%) met inclusion criteria. Out of the 82 patients who received follow-up, 43.9% (N 36) were referred for interventional biopsy including surgical and transbronchial biopsies. In addition, 7.3% (N =6) and 43.9% (N= 36) were referred for surgical resection and repeat CT chest scan, respectively (Figure 1). In our study, 34.9% (N=44) of the patients with pulmonary nodules were nonadherent to any form of follow-up.

In the interventional follow-up group, the majority (85%, N=17) underwent surgical biopsy and the rest had bronchoscopy. Analysis of the pathology results revealed that 75% (N=5) was diagnosed with a primary lung malignancy in the bronchoscopy subgroup. Among the patients who underwent surgical biopsy or resection, 63% (N=32) was diagnosed with a primary lung malignancy in the surgical subgroup.

In patients who did not undergo surgery or bronchoscopy, the CT chest report was analyzed for an explicit comment regarding imaging follow-up recommendation within a time interval by the interpreting radiologist. We found that an explicit recommendation was provided in only 60% (N=53) of the cases. In this group, only 33 of 53 (62%) had a repeat CT chest scan (Figure 2). When the radiologist did not make a specific recommendation (39%), the follow-up rate was 44%, P=0.18, 95% CI (31%, 62%) (Figure 2)

In terms of the duration of time to receiving interventional or surgical follow-up, the majority (74%) underwent the procedure within 3 months, whereas 16% and 9.3% underwent the procedure between 3 and 6 months and after 6 months, respectively Table:1.

Overall, the mean time to completion of lung resection or surgical and interventional follow-up was found to be 180 days, 95% CI (69, 270 days). In the radiological follow-up group, the mean time to completion of repeat CT scan is 229 days, 95% CI (157, 310 days). Despite the radiologist's explicit recommendation for follow-up within a certain interval, only 12 of 36 (33%) underwent repeat imaging within the recommended time frame Table 2.

Figure 1: Study profile and rate of pulmonary nodule follow-up. Interventional follow-up refers to surgical and transbronchial biopsy or cytology from bronchoscopy. Radiological follow-up refers to a repeat CT chest imaging indicated for nodule assessment after an interval time. Several patients underwent surgical resection of the pulmonary nodule(s).

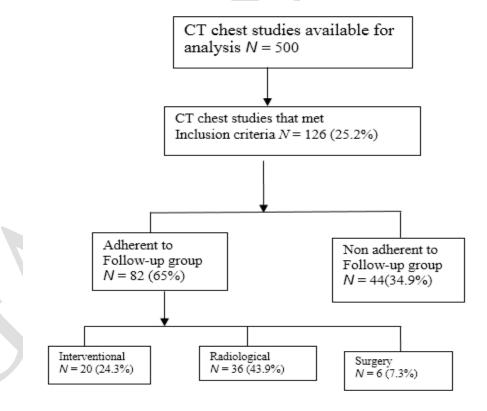

Figure 2: Analysis of follow-up in CTchest reports with vs. without an explicit imaging follow-up time interval recommendation by the interpreting radiologist. The rates of imaging follow-up were compared between the two groups, and this difference was not significant (P 0.15).

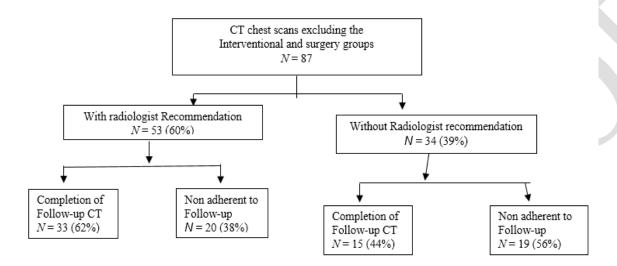

Table 1: Time to receiving interventional, surgical, and radiological follow-up. In the combined surgical and

interventional group,

Duration	No of patients	Percentage
<3months	32	74%
3-6 months	7	16%
>6months	4	9.3%

Table 2: CT chest within the interpreting radiologist's recommended time interval

Duration	No of patients	Percentage
Within recommended time	12	33%
Without recommended time	24	67%

DISCUSSION

It is one of the first to analyze the recent practice in the administration of pulmonary nodules mentioned in CT chest studies at a Chennai tertiary healthcare center in our examination. In, the rate of effective result, precise as a pulmonary nodule above the scale threshold of four mm, turned into 24.2 percent within the NLST screening changed into performed in an excessive-hazard population in comparison to our study little higher 25% because of the distinction in size threshold and patient population.9 and a few research showed that predictable the predominance of lung nodules in North America to be round 23%. 10 many routes that cause the reputation of pulmonary nodules such as lung cancer screening, scientific presentation of respiration signs and symptoms, and incidental findings in studies achieved for other functions.

discovered Our observation that basic demographic elements have been similar in each companies adherent vs. Non-adherent follow-up however; pulmonary nodule size become drastically large inside the former group. Based on Fleischner Society 2017 hints, all nodules without benign capabilities and greater than 6mm require observe-up imaging in each low-hazard and highthreat population.

This result appears perceptive as large nodules are extra related to malignancy and much more likely to a similar investigation. In present take a look at we find a great difference in follow-up between the agencies with and without the radiologist's recommendations.Based on this end result changing into a clean recommendation within the imaging file, which might be communicated to the primary care physician, is one of the most essential steps within pulmonary nodule control. More importantly, this indicates that there are different system elements contributing to the overall ordinary adherence charge that's correlated with D. P. Blagev, J et al have a look at.11 Fascinatingly, having the radiologist's notion written in the idea summary as opposed to in the frame of the report seems to be helpful in increasing observe-up fees. The

exceptional part of our patients had interventional and surgical diagnostics within three months.

However, it's miles uncertain whether or not present process biopsy in less than 3 months as compared to more than 6 months has a tremendous effect on lung cancer's final results and mortality. For occurrence, a few CT chest scans have been completed to rule out pulmonary embolism in the context of a symptomatic patient. The incidental locating of a nodule can be effortlessly ignored. These symptomatic sufferers could additionally be excluded from a screening test.

Therefore, this boundary the generalizability of our facts to lung most cancers screening. Our take a look at confirmed a high adherence rate to comply with up imaging investigation for pulmonary nodules extra than 6mm recognized on CT chest scans at our healthcare facility. These findings replicate the current truth of gift pulmonary nodule prognosis and additionally strongly propose a requirement for development. An ordered referral gadget may be beneficial in nicely triaging and monitoring pulmonary nodules which can doubtlessly change into advanced lung cancer

CONCLUSION

There is a want for improvements within the modern-day perform of pulmonary nodule analysis at healthcare center.

REFERENCE:

- 1. H. MacMahon, D. P. Naidich, J. M. Goo et al., "Guidelines for management of incidental pulmonary nodules detected on CT images: from the Fleischner Society 2017," *Radiology*, vol. 284, no. 1, pp. 228–243, 2017.
- 2. M. E. J. Callister, D. R. Baldwin, A. R. Akram et al., "British *oracic Society guidelines for the investigation and management of pulmonary nodules: accredited by NICE," -orax,vol. 70, pp. ii1-ii54, 2015.
- 3. Tuddenham WJ. Glossary of terms for thoracic radiology: recommendations of the Nomenclature Committee of the Fleischner Society. *AJR Am J Roentgenol*. 1984; 143 (3):509 517.
- 4. Rivera MP, Mehta AC, Wahidi MM. Establishing the diagnosis of lung cancer: diagnosis and management of lung cancer, 3rd ed: American College of Chest Physicians evidence-based clinical practice guidelines. *Chest*. 2013; 143 (5) (suppl): e142S e165S.
- 5. Crow J, Slavin G, Kreel L. Pulmonary metastasis: A pathologic and radiologic study. Cancer 1981;47:2595-602
- 6. Macmahon H, Naidich DP, Goo JM, Lee KS, Leung AN, Mayo JR, *et al.* Special report: Guidelines for management of incidental pulmonary nodules detected on CT images: From the Fleischner society 2017.Radiology 2017;284:228-43.
- 7. Benjamin MS, Drucker EA, McLoud TC, Shepard JA. Small pulmonary nodules: Detection at chest CT and outcome. Radiology 2003;226:489–93.
- 8. B. MacMahon H, Naidich DP, Goo JM, Lee KS, Leung AN, Mayo JR. Guidelines for management of incidental pulmonary nodules detected on CT images: From the Fleischner Society 2017. Radiology 2017;284:228-43.
- 9. The National Lung Screening Trial Research Team, "Reduced lung-cancer mortality with low-dose computed tomographic screening," *New England Journal of Medicine*, vol. 365, no. 5,pp. 395–409, 2011.
- 10. M. E. J. Callister, D. R. Baldwin, A. R. Akram et al., "British*oracic Society guidelines for the investigation and management of pulmonary nodules: accredited by NICE," -orax, vol. 70, pp. ii1-ii54, 2015.
- 11. D. P. Blagev, J. F. Lloyd, K. Conner et al., "Follow-up of incidental pulmonary nodules and the radiology report," *Journal of the American College of Radiology*, vol. 11,pp. 378–383, 2014.